Contents lists available at ScienceDirect



Interdisciplinary Neurosurgery



journal homepage: www.elsevier.com/locate/inat

Case Reports & Case Series

Proximal stump of an occluded middle cerebral artery mimicking a ruptured saccular aneurysm



Yuhei Ito*, Kaima Suzuki, Toshiki Ikeda, Hiroki Kurita

Department of Cerebrovascular Surgery, International Medical Center, Saitama Medical University, Hidaka, Japan

ABSTRACT

It is difficult to distinguish a stump of occluded intracranial arteries from saccular aneurysms on computed tomography (CT) and angiography images. To our knowledge, a middle cerebral artery (MCA) vascular stump which mimicking an aneurysm is extremely rare. Although several cases of MCA vascular stump have been reported, they are usually asymptomatic or involve cases of ischemic stroke. Herein, we report a unique case of an occluded middle cerebral artery stump, which was considered as the source of a subarachnoid hemorrhage on preoperative CT angiogram images.

A 63-year-old female was transferred to our department because of generalized seizures. She has been regularly undergoing dialysis because of diabetic nephropathy and was on dual antiplatelet therapy after a percutaneous coronary intervention. On admission, she was drowsy but had no focal neurological deficits. Brain computed tomography (CT) showed a subarachnoid hemorrhage (SAH) in the right sylvian fissure (Fig. 1; left). Three-dimensional computed tomography angiography (3D-CTA) revealed an aneurysmal distention at the bifurcation of the right middle cerebral artery (MCA) associated with proximal stenosis (Fig. 1; right). The MoyaMoya phenomenon was not described on the 3D-CTA. She underwent urgent craniotomy for repair of a presumably ruptured aneurysm. However, intraoperatively, we discovered that the lesion was a stump of the occluded branch of the MCA (Fig. 2). Furthermore, there was no evidence of dissection of the proximal portion of the MCA. Postoperatively, she recovered without neurological deterioration. Repeat CT angiography revealed no apparent source of bleeding. The relationship between antiplatelets and non-aneurysmal SAH has been reported [1]. In this case, the dual antiplatelet therapy might have contributed to the SAH.

A stump of the occluded MCA that mimics an aneurysm has been reported previously [2–5]. These cases were identified by ischemic symptoms, such as aphasia or hemiparesis [2,4,5], or discovered incidentally in asymptomatic cases [3]. A few reports showed there is MoyaMoya phenomenon in distal trunk of the proximal stump of occluded MCA, and that may provide a clue to the diagnosis [4]. Past several reports described that stump of the MCA should be considered if

the aneurysm on the image has a tapered, conical shape [3,6]. Dissection of MCA may also cause SAH and infarction. In previous reports, it commonly can show segmental stenosis of the involved vessel segment [7]. For this reason, in the preoperative examination, MCA dissection could be the cause of SAH in this case. However, MCA dissection was denied from intraoperative findings. Those findings are often observed in Digital subtraction angiography (DSA). In Japan, it has become common to perform SAH surgery based on CTA evaluation instead of DSA [8], and DSA was also skipped in this case. If we performed DSA, it might have led to the diagnosis of stump of the MCA. Furthermore, Khattar et al. reported the usefulness of MRI sampling perfection with application optimized contrasts using different flip angle evolution (SPACE) sequences to identify vessels when they are not patent [6].

However, accurate neuroradiological diagnosis requires further elucidation because of its unusual occurrence. Our case is unique given its association with SAH, and with the matched localization. This case serves as a reminder of this fairly rare condition that can be associated with SAH. This finding is important for neurosurgeons who perform surgery of SAH.

Declaration of Competing Interest

The authors declare that they have no known competing financial interests or personal relationships that could have appeared to influence the work reported in this paper.

E-mail address: y-ito@fmu.ac.jp (Y. Ito).

https://doi.org/10.1016/j.inat.2020.100790

Received 29 February 2020; Received in revised form 10 May 2020; Accepted 24 May 2020 Available online 26 May 2020 2214-7519/ © 2020 The Authors. Published by Elsevier B.V. This is an open access article under the CC BY-NC-ND license (http://creativecommons.org/licenses/by-nc-nd/4.0/).

Abbreviations: CT, Computed tomography; 3D-CTA, Three-dimensional computed tomography angiography; MCA, Middle cerebral artery; SAH, Subarachnoid hemorrhage

^{*} Corresponding author at: Department of Cerebrovascular Surgery, International Medical Center, Saitama Medical University, 1397-1, Yamane, Hidaka-City, Saitama, Japan.

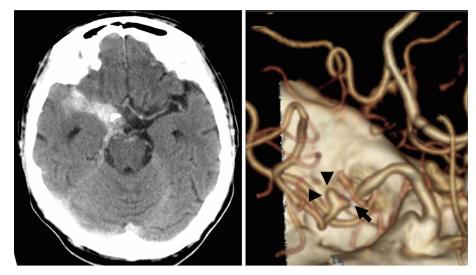

Fig. 1. Computed tomography (CT) image (left) shows a subarachnoid hemorrhage in the right sylvian fissure. Three-dimensional CT angiography (right) shows an aneurysmal distention at the bifurcation of the right middle cerebral artery (arrow heads) associated with proximal stenosis (arrow).

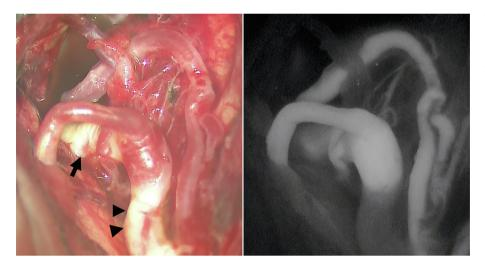

Fig. 2. Intraoperative photograph (left) and indocyanine green videoangiogram (right) shows the occluded branch of the middle cerebral artery (MCA; arrow heads) and arteriosclerosis of the proximal MCA (arrow). (For interpretation of the references to colour in this figure legend, the reader is referred to the web version of this article.)

References

- [1] J.A. Ellis, M.M. McDowell, S.A. Mayer, S.D. Lavine, P.M. Meyers, E.S. Connolly, The role of antiplatelet medications in angiogram-negative subarachnoid hemorrhage, Neurosurgery 75 (5) (2014) 530–535 discussion 4-5.
- [2] J.H. Lee, J.K. Ko, S.W. Lee, C.H. Choi, Occlusion of the middle cerebral artery branch mimicking aneurysm, J. Korean Neurosurg. Soc. 42 (5) (2007) 413–415.
- [3] J. Park, S.K. Baik, Y. Kim, I.S. Hamm, Occluded vascular stump mimicking middle cerebral artery bifurcation aneurysm: report of 2 cases, Surg. Neurol. 70 (6) (2008) 664–667 discussion 7.
- [4] J. Yu, Y. Zhang, H. Wang, Occluded middle cerebral artery vascular stump mimicking aneurysm: case report and review of literature, Pak J. Med. Sci. 29 (3) (2013) 869–871.
- [5] P. Monica Smith, T. Rafael, G. Philippe, Middle cerebral artery branch occlusion mimicking a saccular aneurysm on 3D digital subtraction angiography, J. Neurosurg. JNS 109 (6) (2008) 1123–1125.
- [6] N.K. Khattar, A.C. White, S.W. Adams, Z.S. Aljuboori, M.J. Wilder, R.K. Downs, et al., Republished: MRI SPACE sequence confirmation of occluded MCA M2 dissection stump masquerading as a ruptured MCA aneurysm, J Neurointerv Surg. 11 (11) (2019) e10.
- [7] G. Asaithambi, P. Saravanapavan, V. Rastogi, S. Khan, S. Bidari, A.Y. Khanna, et al., Isolated middle cerebral artery dissection: a systematic review, Int. J. Emerg. Med. 7 (1) (2014) 44.
- [8] M. Matsumoto, M. Sato, M. Nakano, Y. Endo, Y. Watanabe, T. Sasaki, et al., Threedimensional computerized tomography angiography-guided surgery of acutely ruptured cerebral aneurysms, J. Neurosurg. 94 (5) (2001) 718–727.